

5th

International Congress
of Breast Disease Centers

2015

Trends in risk reducing surgery



Dr. M. Danaei
Head of Breast Unit
Marienhospital Aachen
Germany

Risk factors for breast cancer:

- personal history
- family history / genetic predisposition
- lifestyle factors
- oestrogen and progesterone exposure
- hormone replacement therapy after menopause?
- radiation to the chest given at a young age
- detection of lesions of borderline malignancy
- 1% to 2% chance per year of developing a second breast cancer in opposite breast

Risk estimation invasive breast cancer:

low
risk

lymph node status
negative

hormone-receptor
positive

HER2-negative

age > 50

grade 1

medium
risk

lymph node status
positive

hormone-receptor
negative

HER2-positive

age < 50

grade 2

tumour size?

high
risk

triple
negative

age < 30

grade 3

Risk reducing: surgical planning process



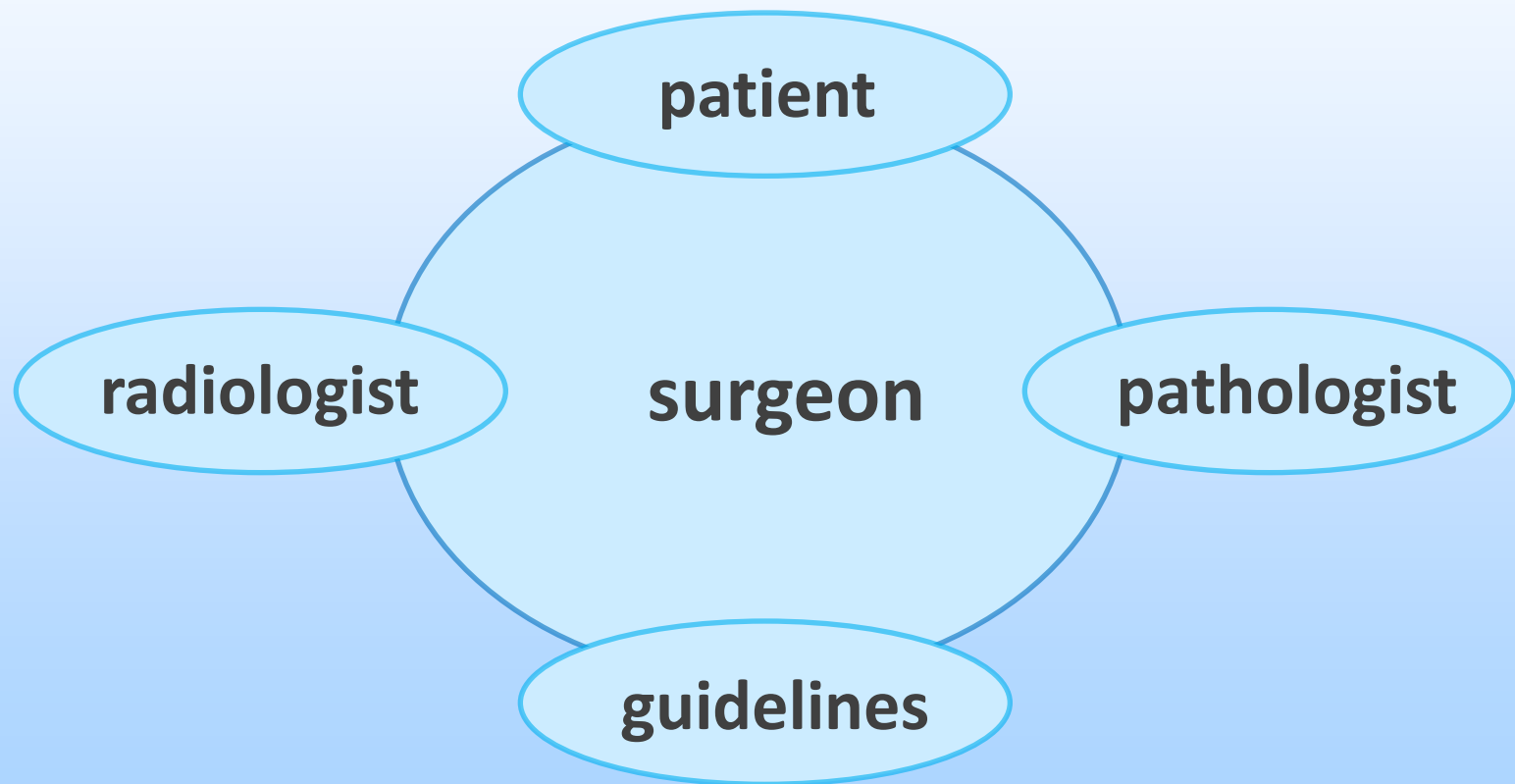

Tumour board

Risk reducing: Preventive

Prevent breast cancer



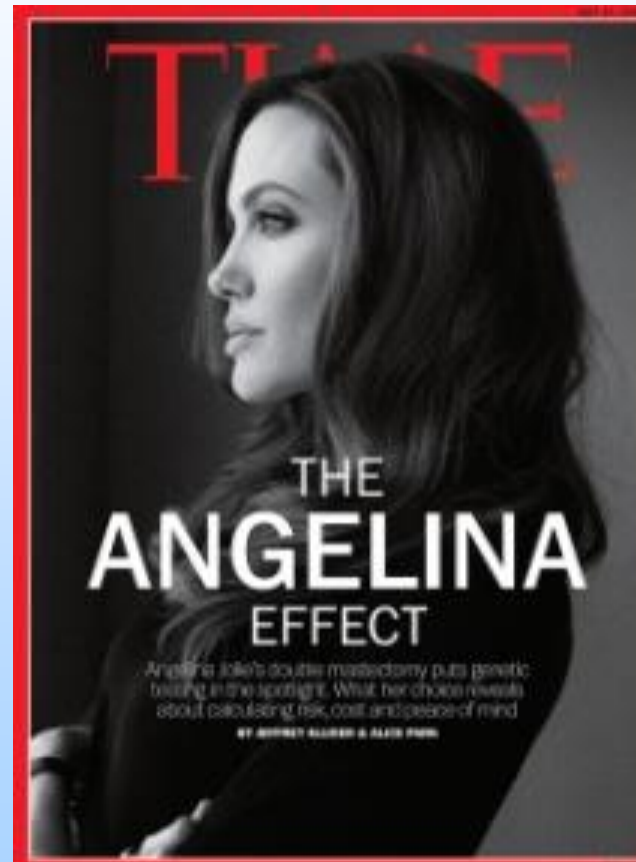

Prevent breast cancer

BRCA2/-1 mutation: preventive mastectomy



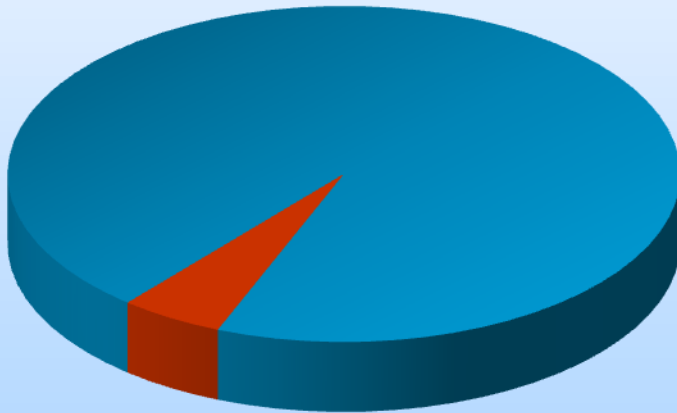

reduction of breast
cancer risk by 95 %

Prevent breast cancer

Remove nipple-areola complex?

Prevent breast cancer

Patient with BRCA mutation

**Bilateral prophylactic skin sparing
mastectomy, including plastic
surgery breast reduction**



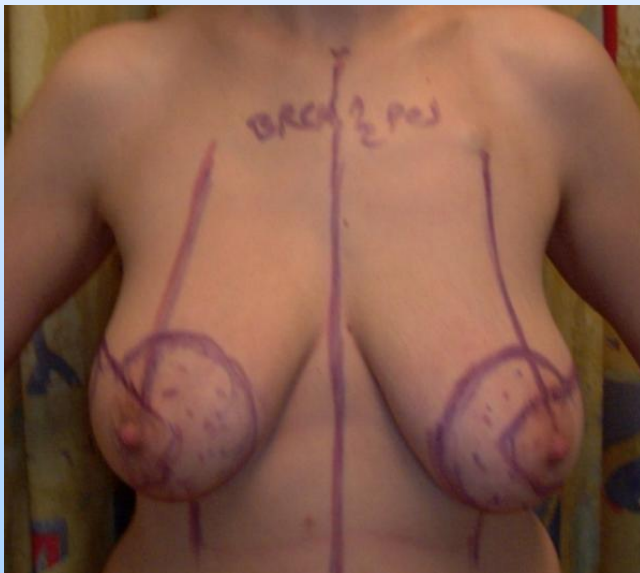

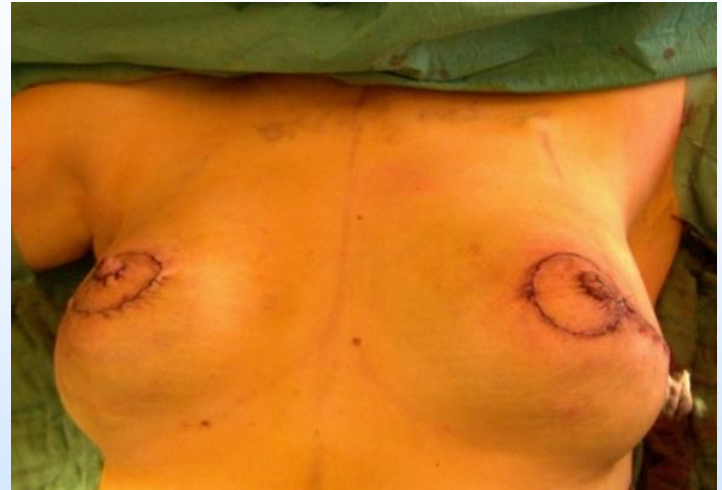

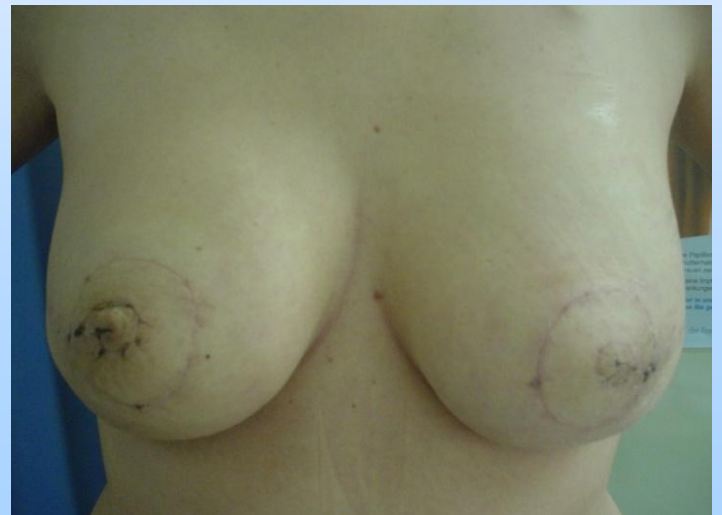

three weeks postoperative

Prevent breast cancer

Bilateral prophylactic skin sparing mastectomy & reconstruction nipple-areola complex



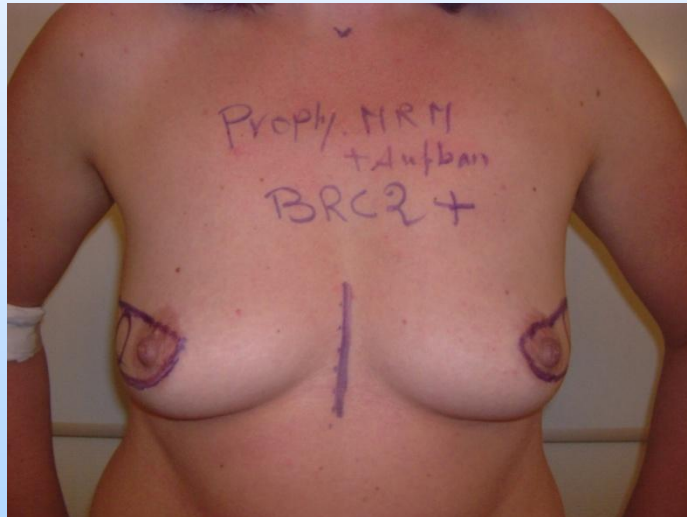

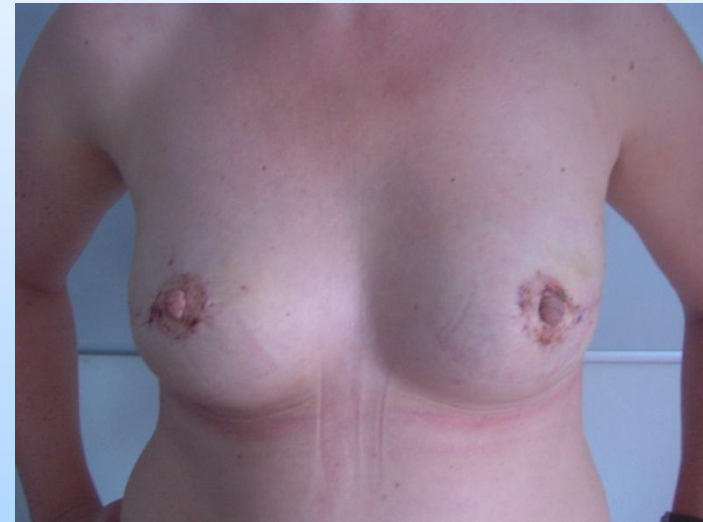

two weeks postoperative

Prevent breast cancer

Patient diagnosed with breast cancer of the left breast,
detected BRCA mutation



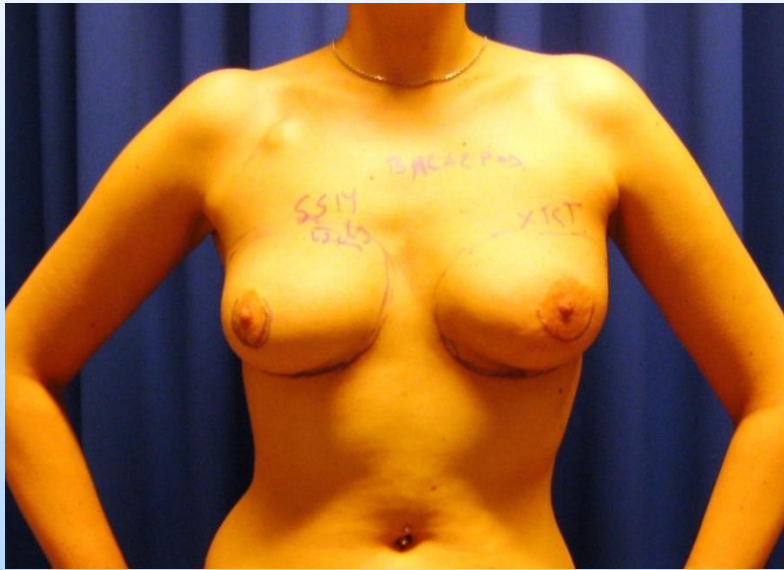

**After breast
conserving therapy, CHT
and radiation left breast**



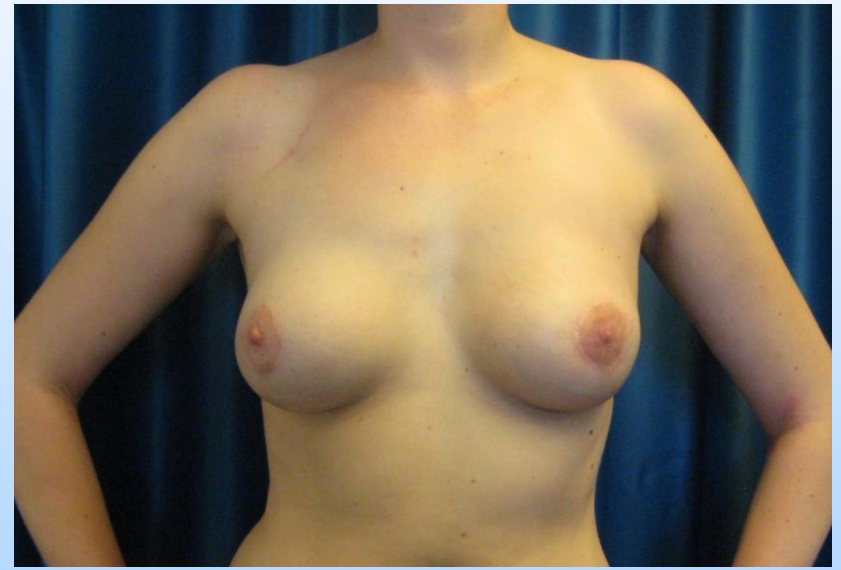

**SSM on both sides
one year postoperative
because of BRCA mutation**

Risk reducing:
Avoid R1 in the first step

Avoid R1 in the first step

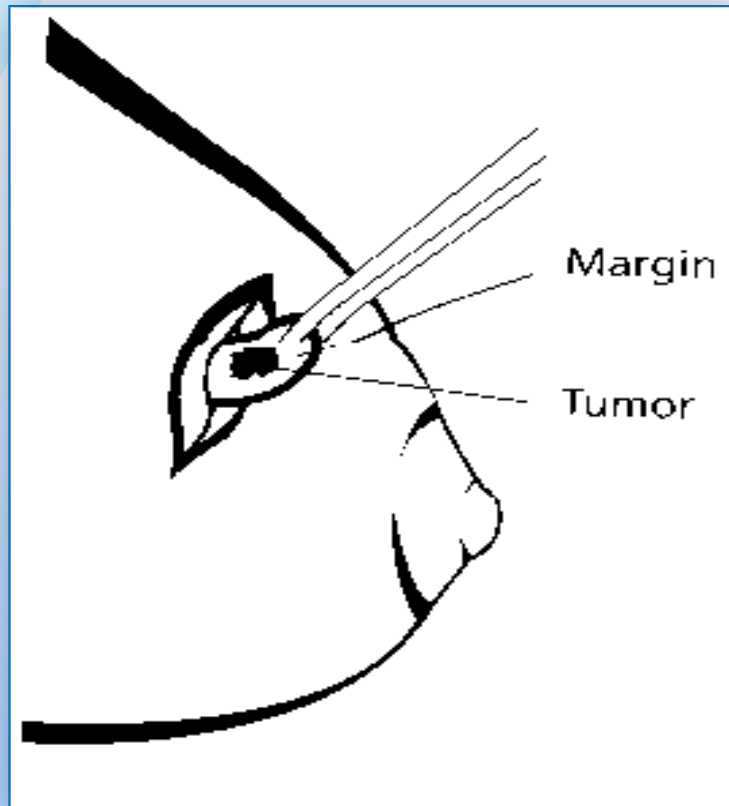

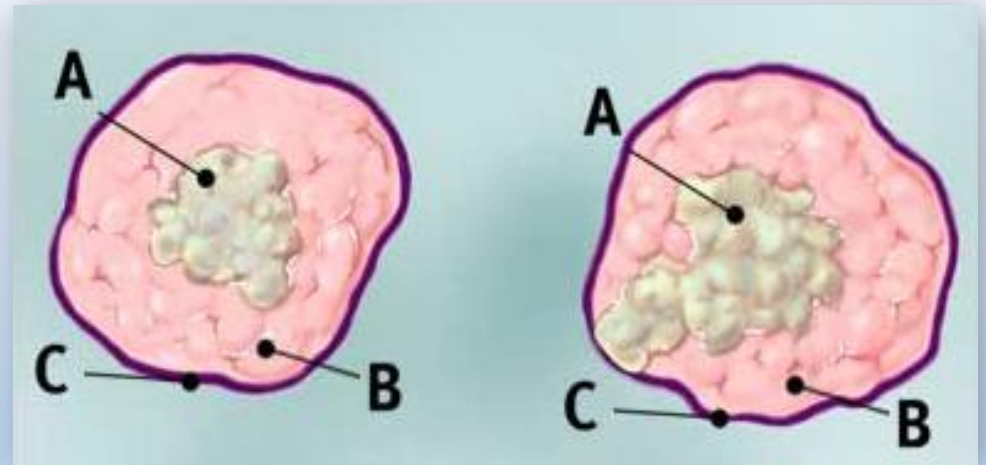

Pathologic margin status

Higher incidence of positive margins on lumpectomy in patients with extensive DCIS

Avoid R1 in the first step

Modern imaging diagnostics



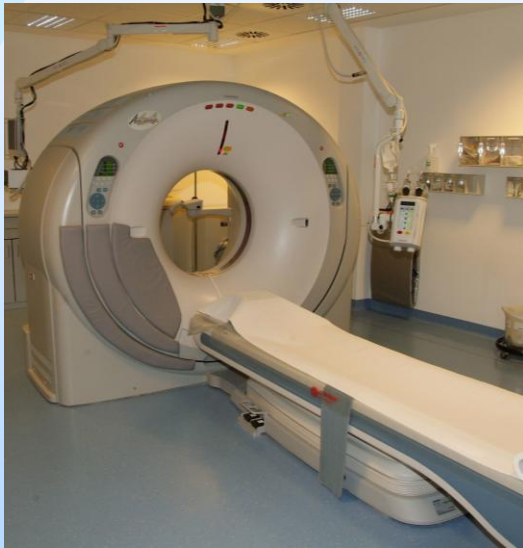

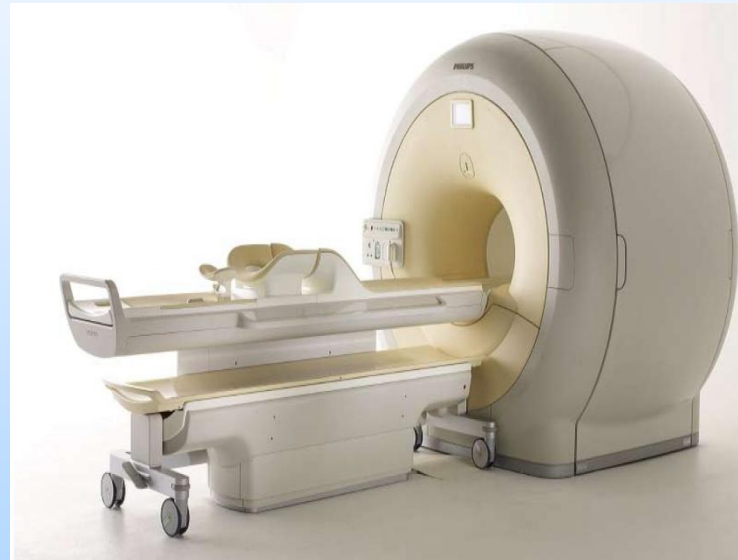

**Negative margins,
detection of multicentric/multifocal diseases
and no “size-surprise”**

Avoid R1 in the first step

Magnetic resonance tomography?

- different experiences and opinions
- depending on expert knowledge of finding doctor

▶ yet unsuitable as guideline

Avoid R1 in the first step

- wire marking
- specimen radiography
- specimen sonography



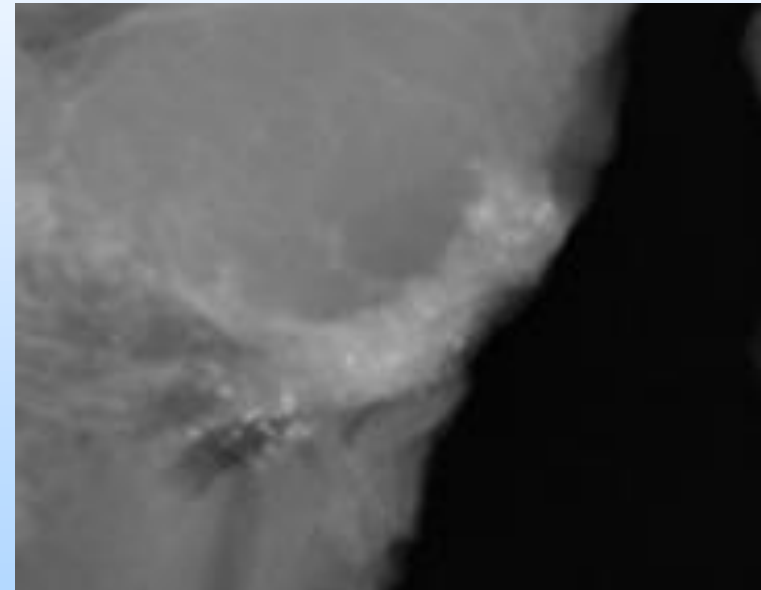

Cosmetic result and oncological safety quality of living

- satisfying cosmetic result
- reduce disease-induced suffering & avoid complications

oncological safety

- prevent relapses
- increase survival rate



Risk reducing: Avoid lymph oedema



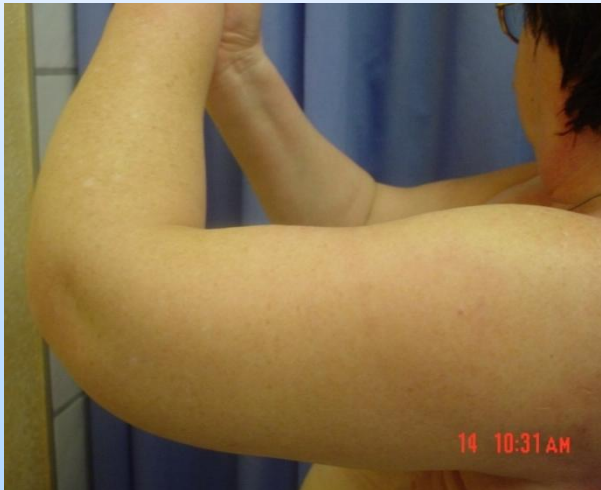

**conventional
axilla dissection**



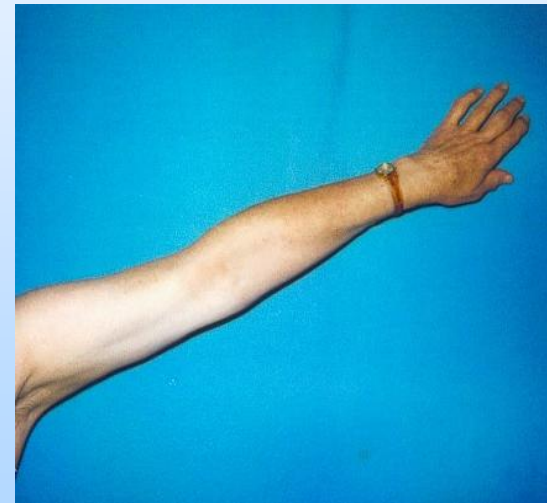

**sentinel node
biopsy**

DCIS - Risk reducing: Avoid side effects of radiotherapy



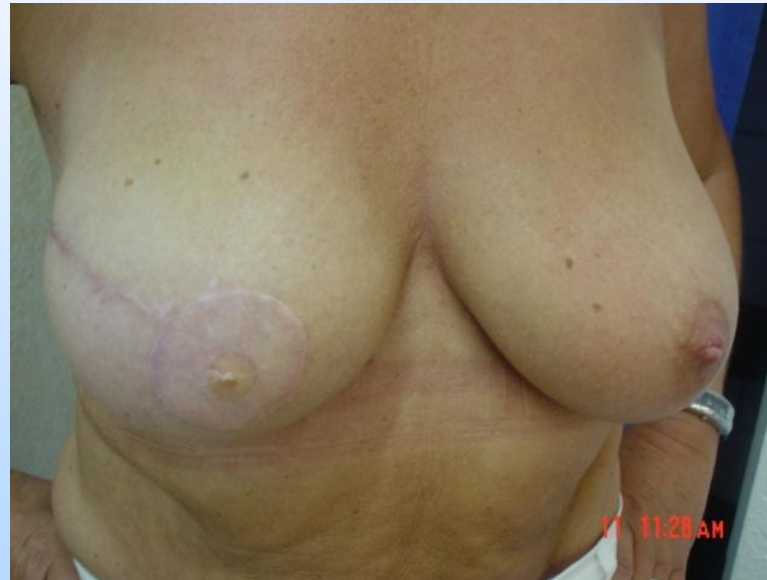

DCIS: skin sparing mastectomy
& reconstruction nipple-areola complex

DCIS - Risk reducing: Avoid side effects of radiotherapy



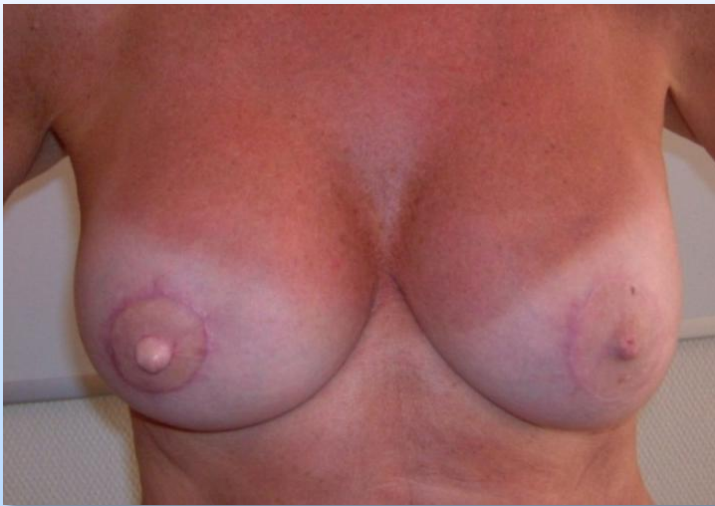

DCIS: skin sparing
mastectomy right breast,
reductive surgery left breast



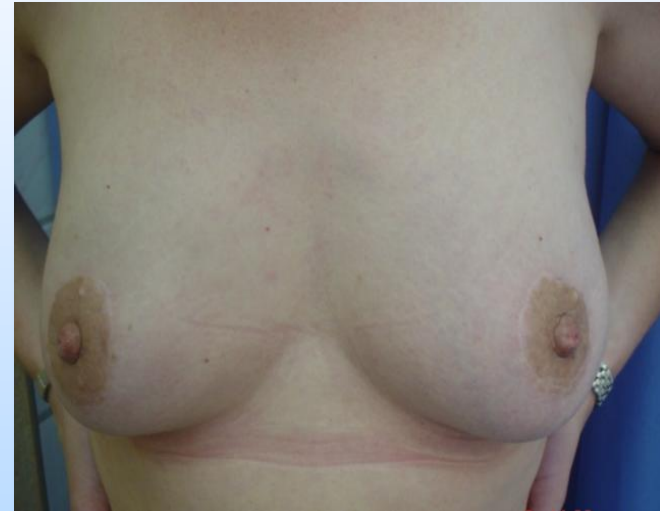

DCIS: skin sparing
mastectomy
left breast

Breast Cancer - Risk reducing: Avoid side effects of radiotherapy



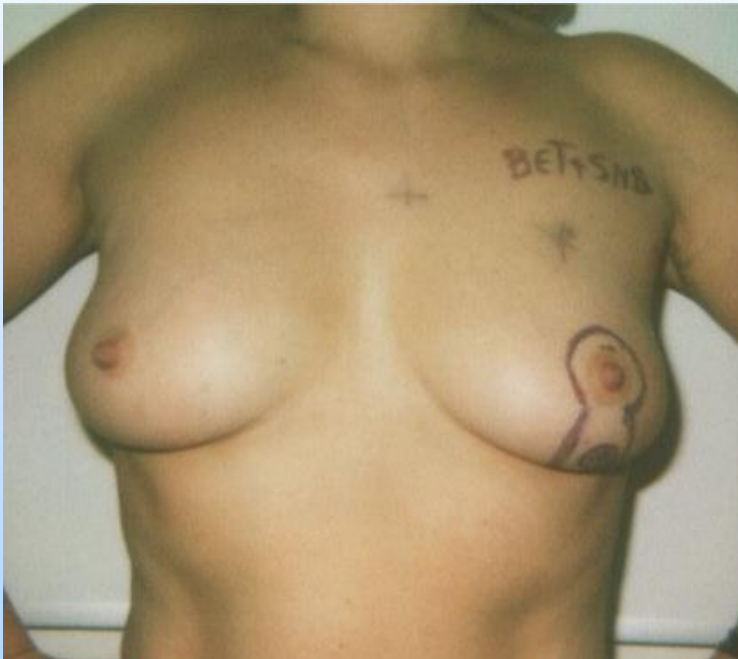

Breast cancer: planning
breast conserving therapy



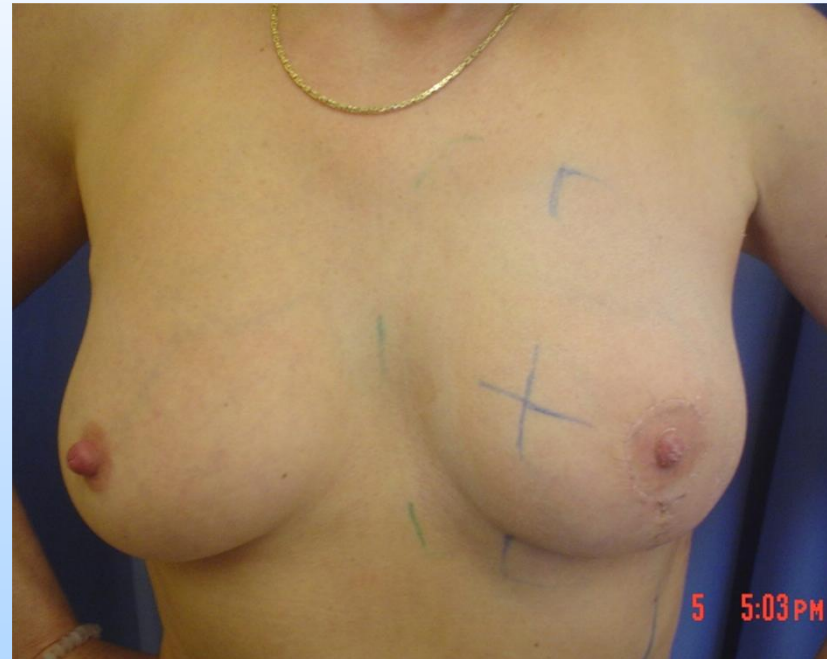

status after radiotherapy

Breast Cancer - Risk reducing:

Avoid side effects of radiotherapy



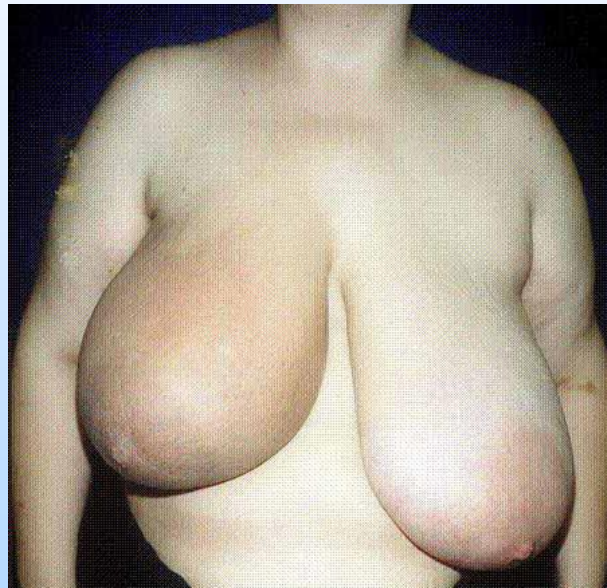

**voluminous breast
after radiation**

Breast Cancer - Risk reducing: Avoid side effects of radiotherapy

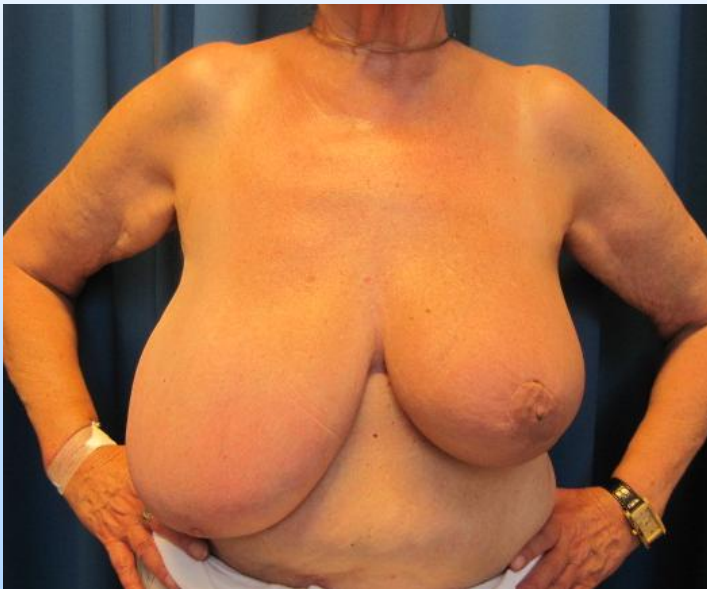

breast conserving therapy
including reduction plastic
left side **before radiation**

good operation technique leads to
good medical and cosmetic results
after radiation

breast conserving therapy:
avoid relapse /
satisfying cosmetic result

avoid relapse / satisfying cosmetic result



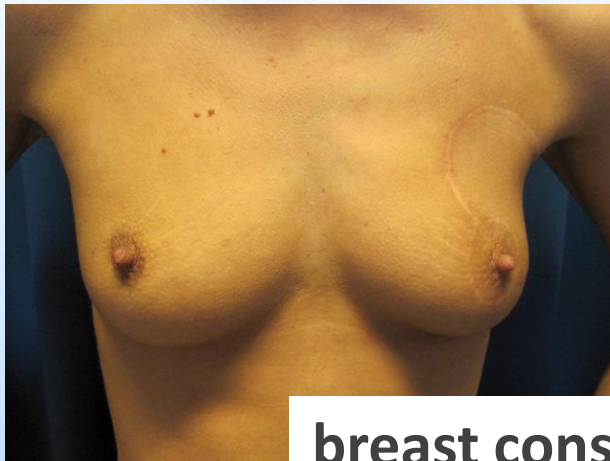

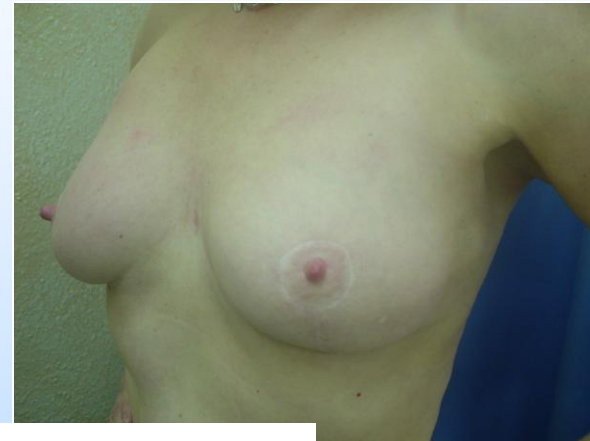

breast conserving therapy



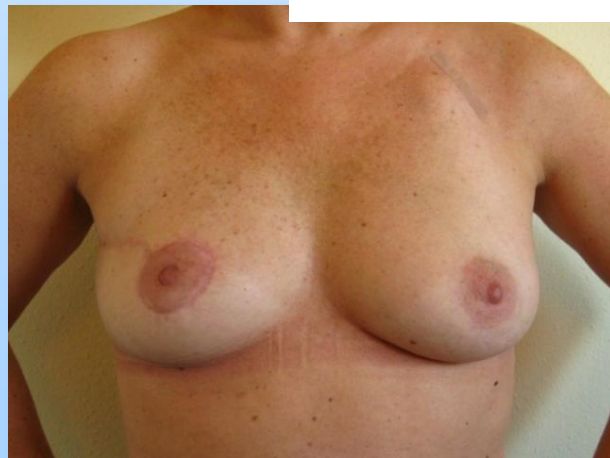

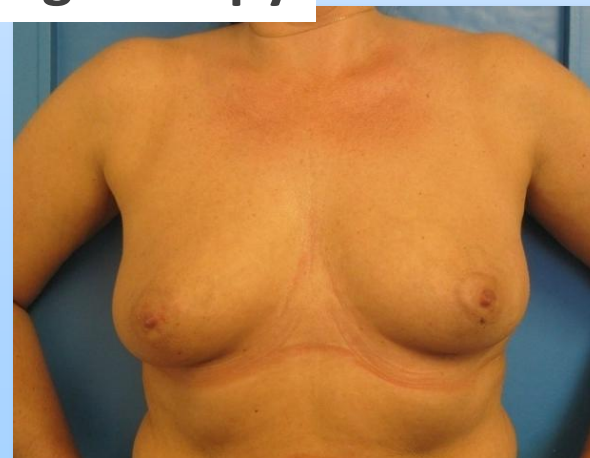

avoid relapse / satisfying cosmetic result

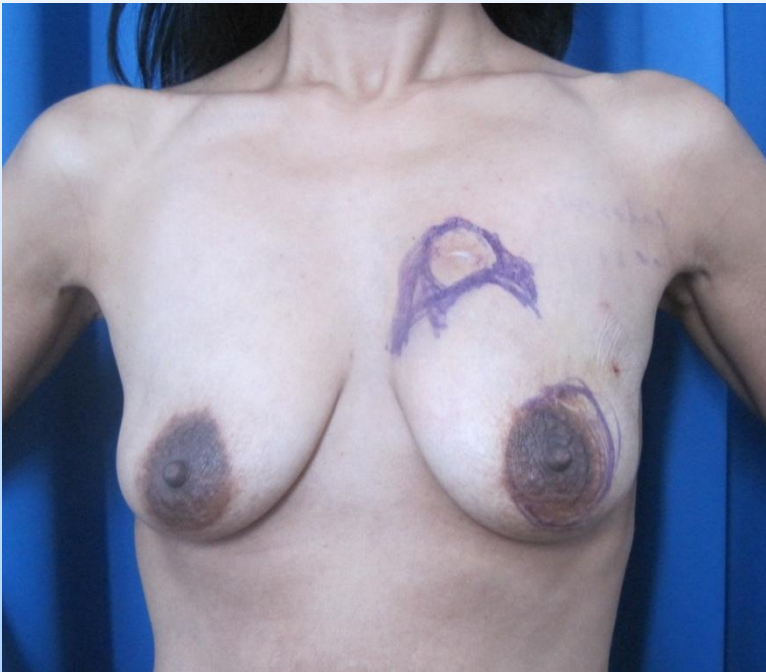

**breast conserving therapy:
location in no-men's land**



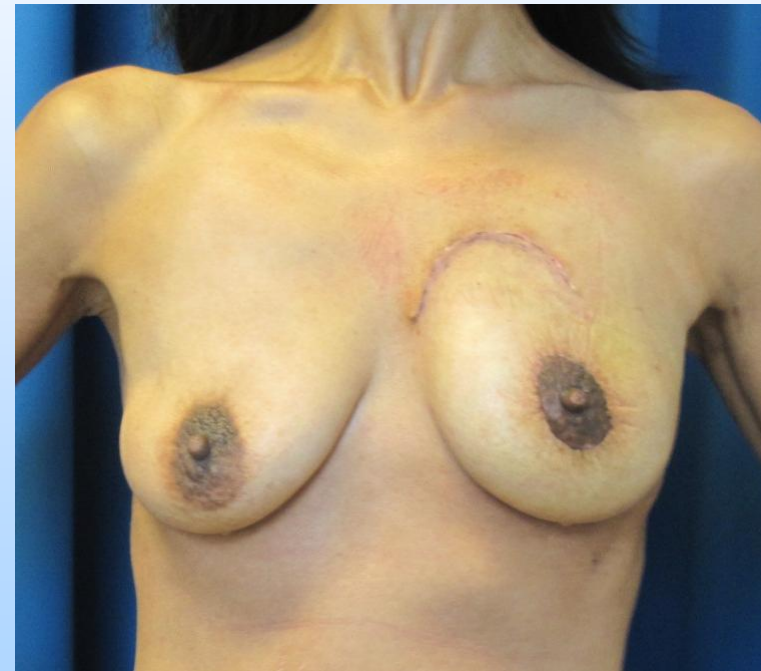

10 days post operative

avoid relapse / satisfying cosmetic result



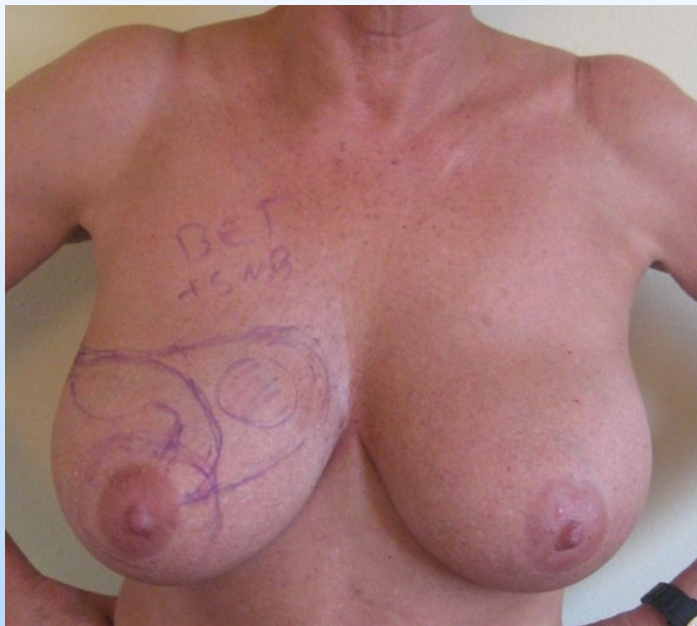

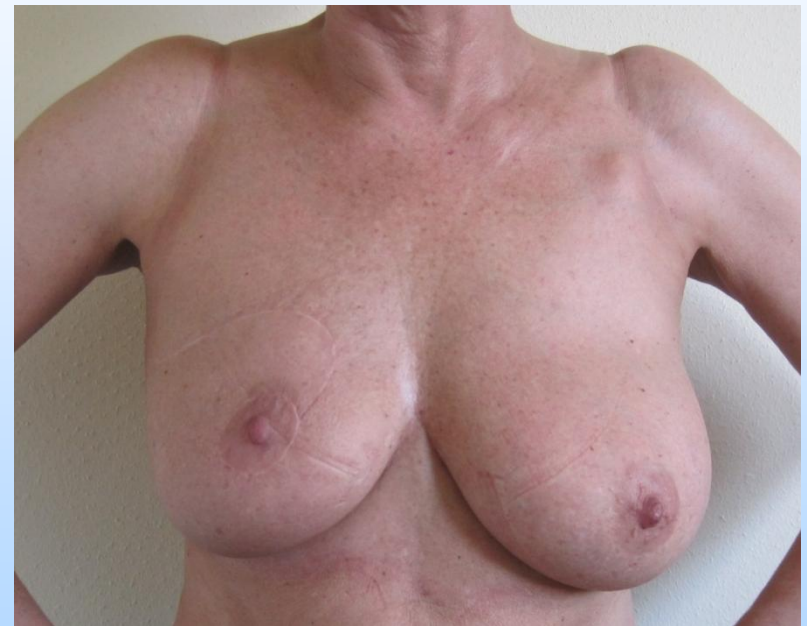

breast conserving therapy: location in no-men's land

avoid relapse / satisfying cosmetic result



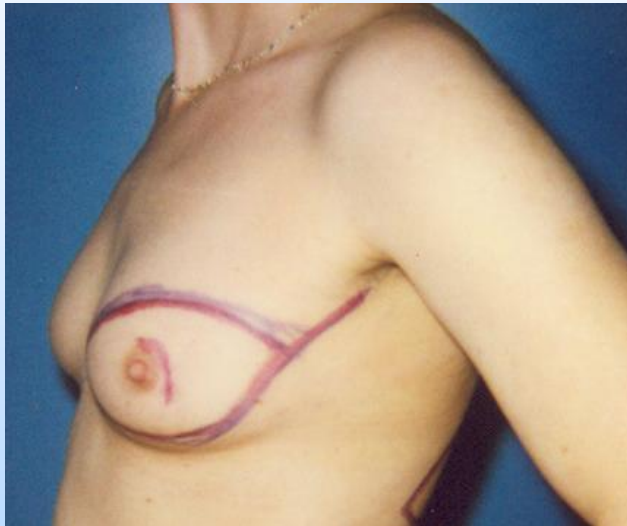

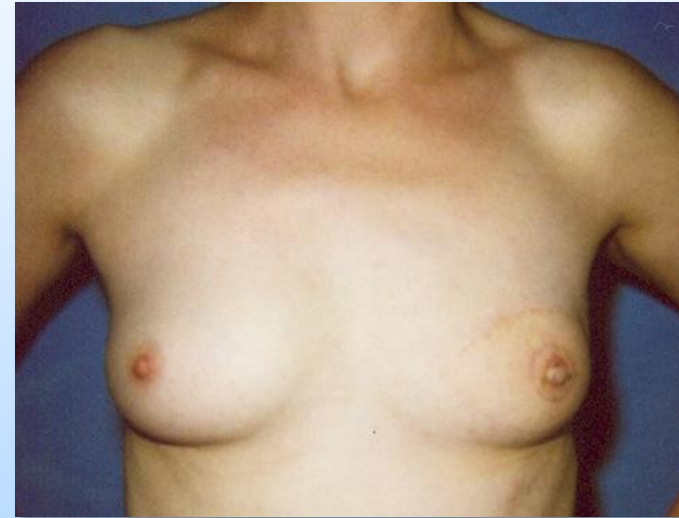

Volume alignment with own tissue (Latissimus) and prosthesis

avoid relapse / satisfying cosmetic result



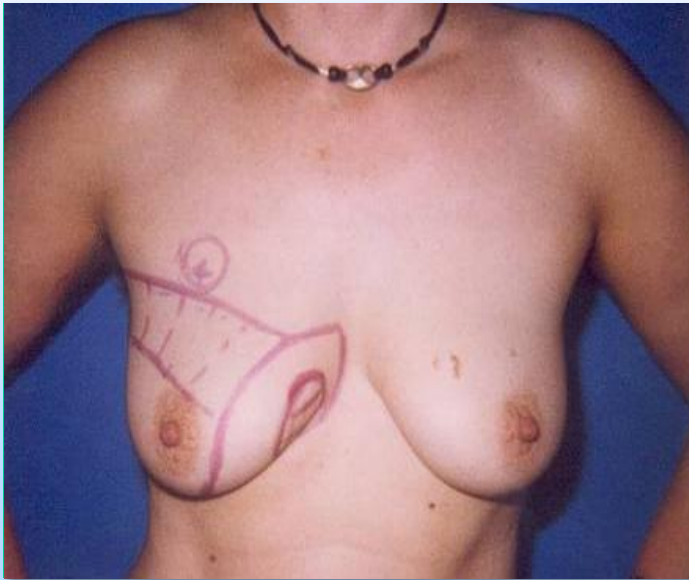

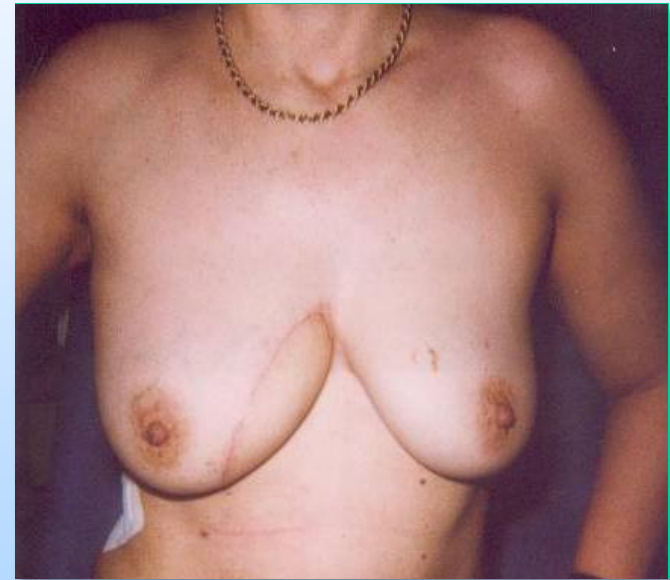

Volume alignment with own tissue (Latissimus)

avoid relapse / satisfying cosmetic result



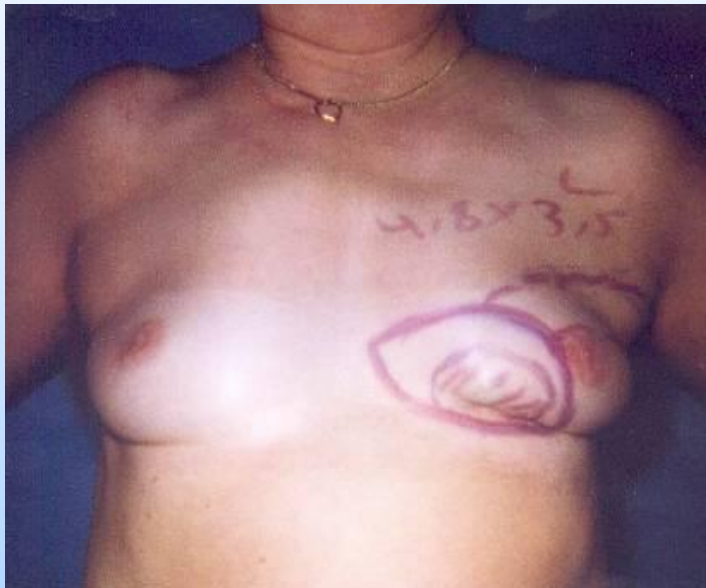

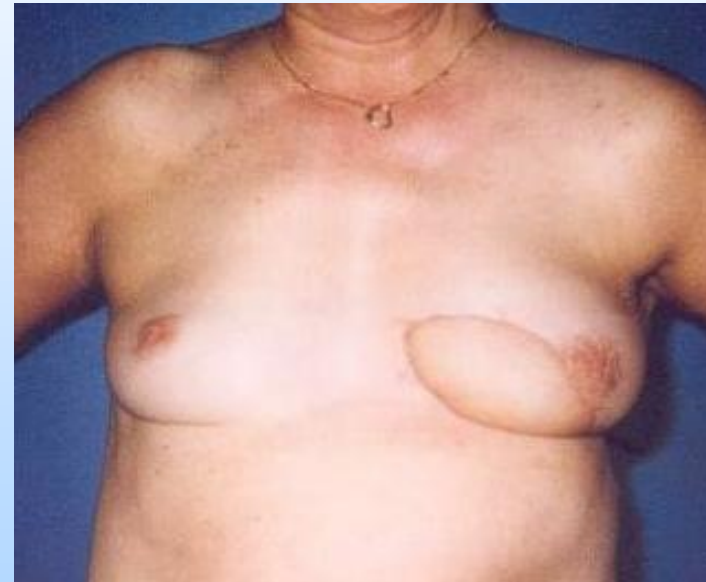

Volume alignment with own tissue (Latissimus)

avoid relapse / satisfying cosmetic result



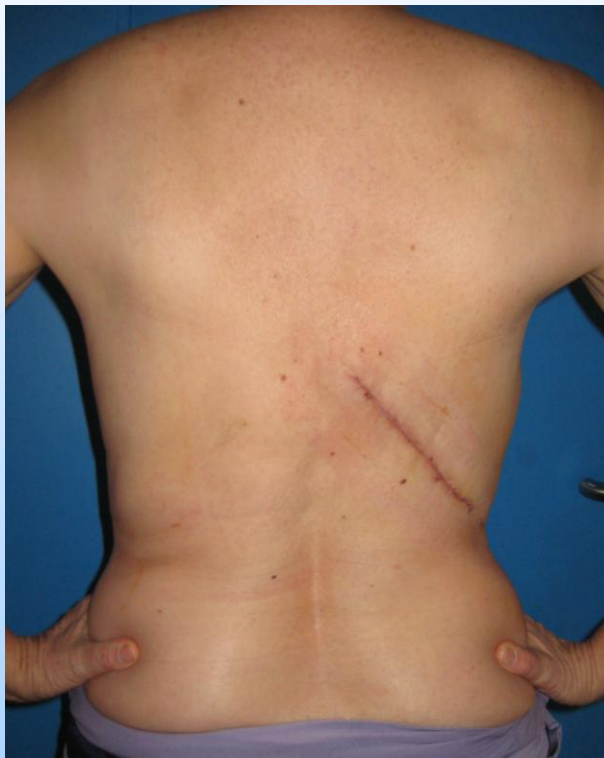

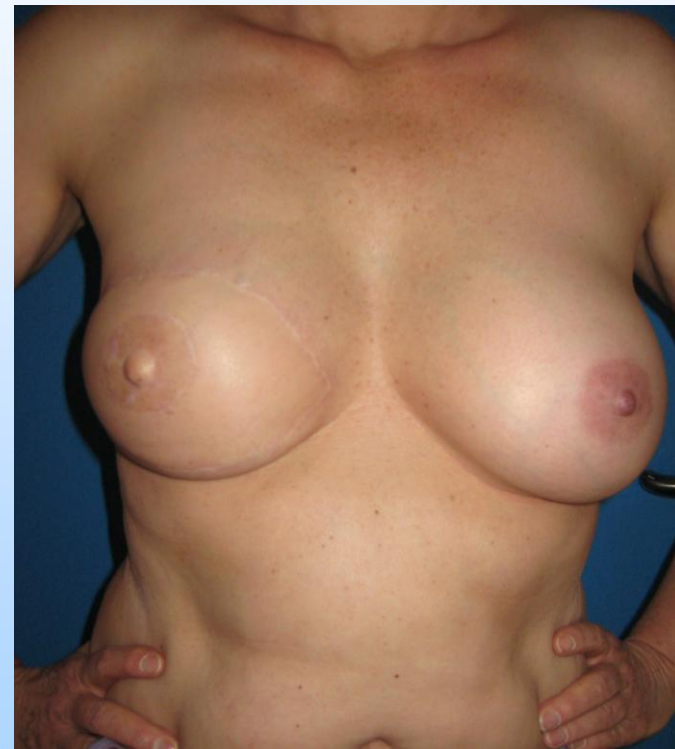

Volume alignment with own tissue (Latissimus)

avoid relapse / satisfying cosmetic result



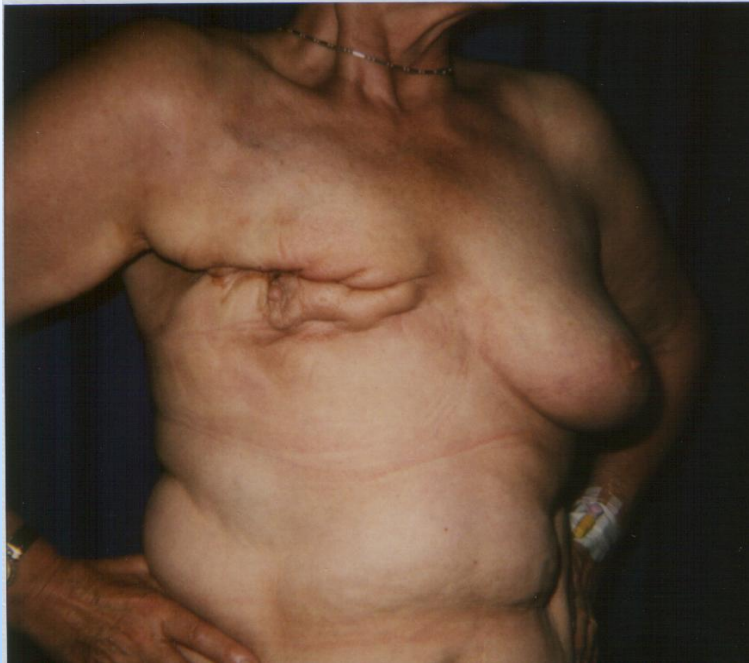

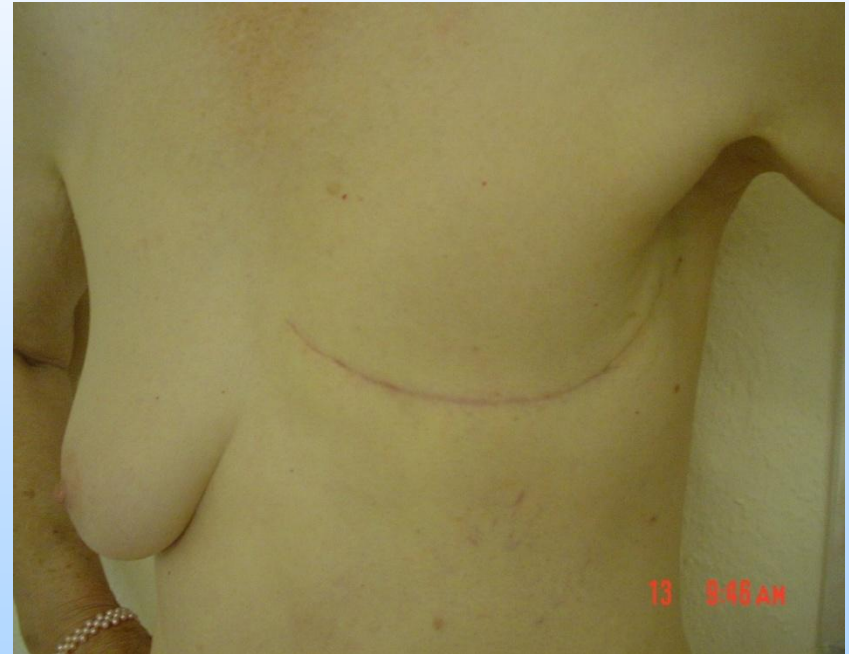

Mastectomy

avoid relapse / satisfying cosmetic result



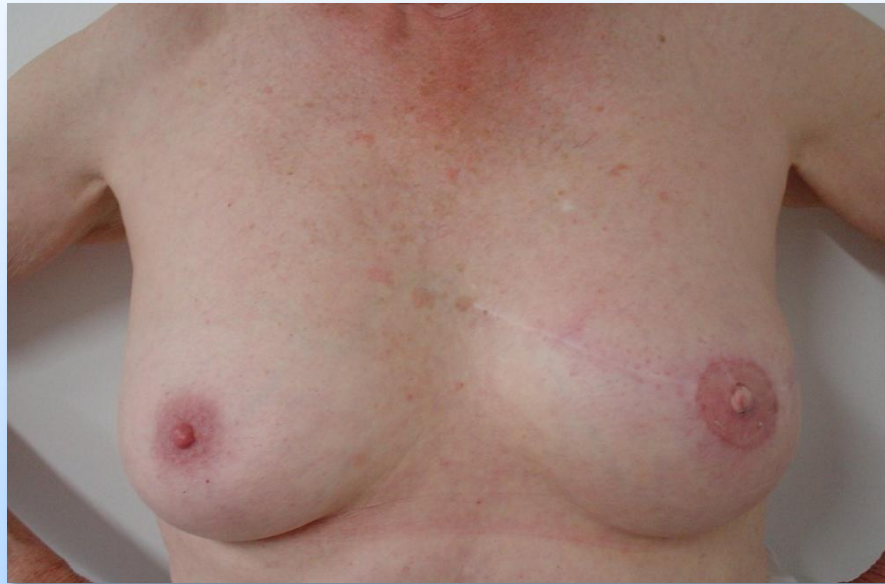

**Breast reconstruction with expander, prosthesis
and nipple-areola-complex**

avoid relapse / satisfying cosmetic result



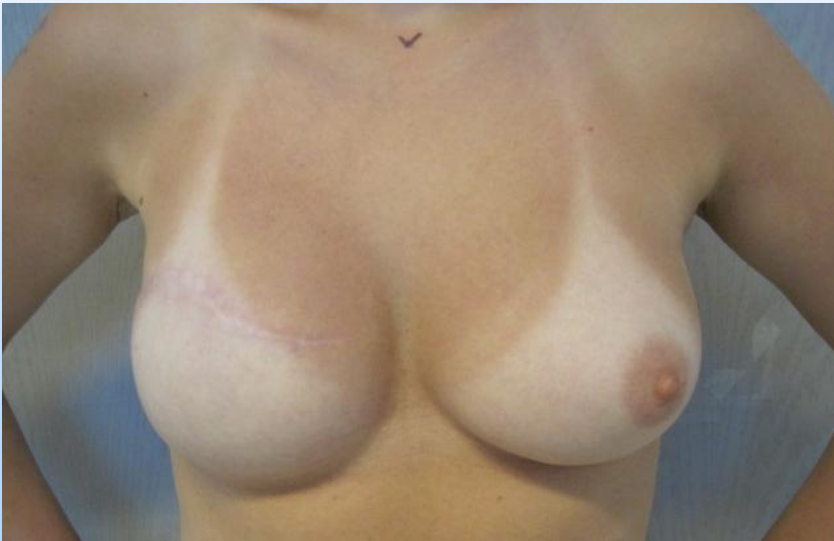

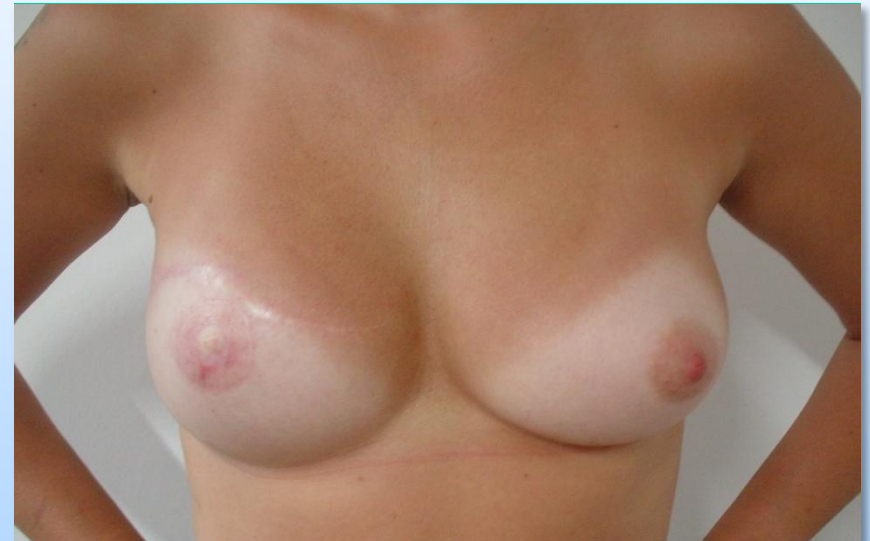

**Breast reconstruction with expander, prosthesis
and nipple-areola-complex**

Risk reducing:

Quality of living

Quality of living



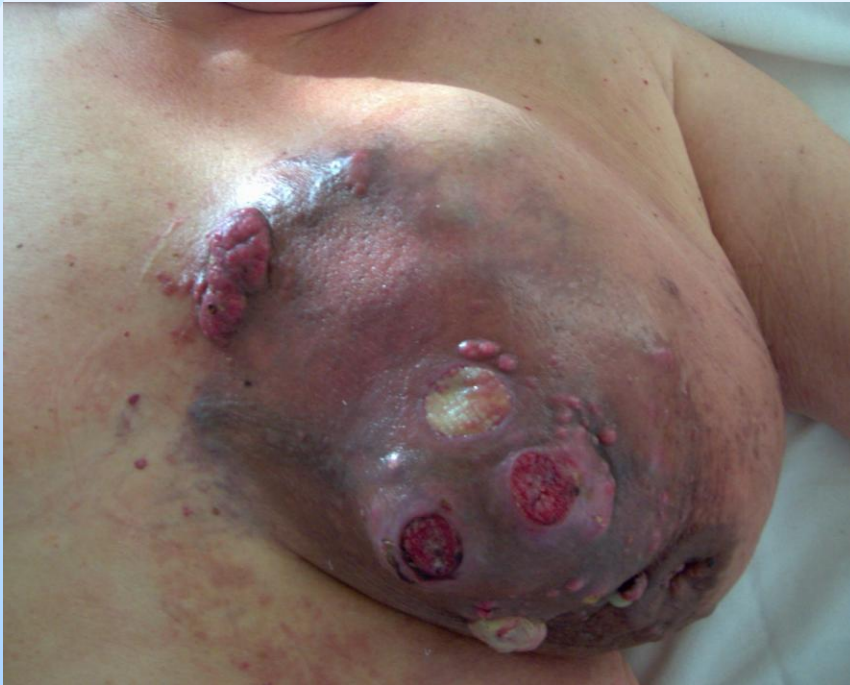

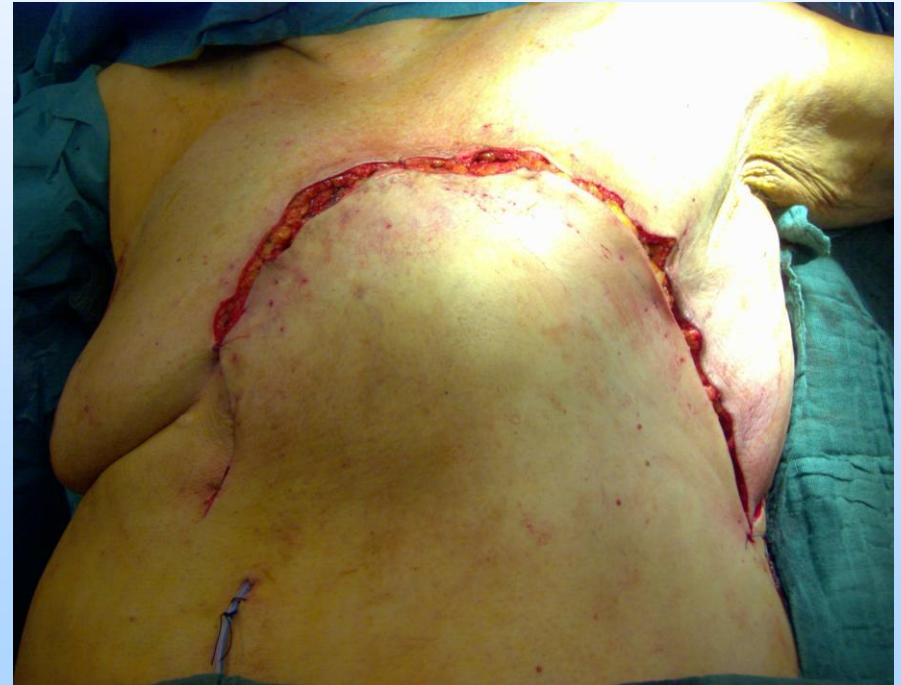

Quality of living



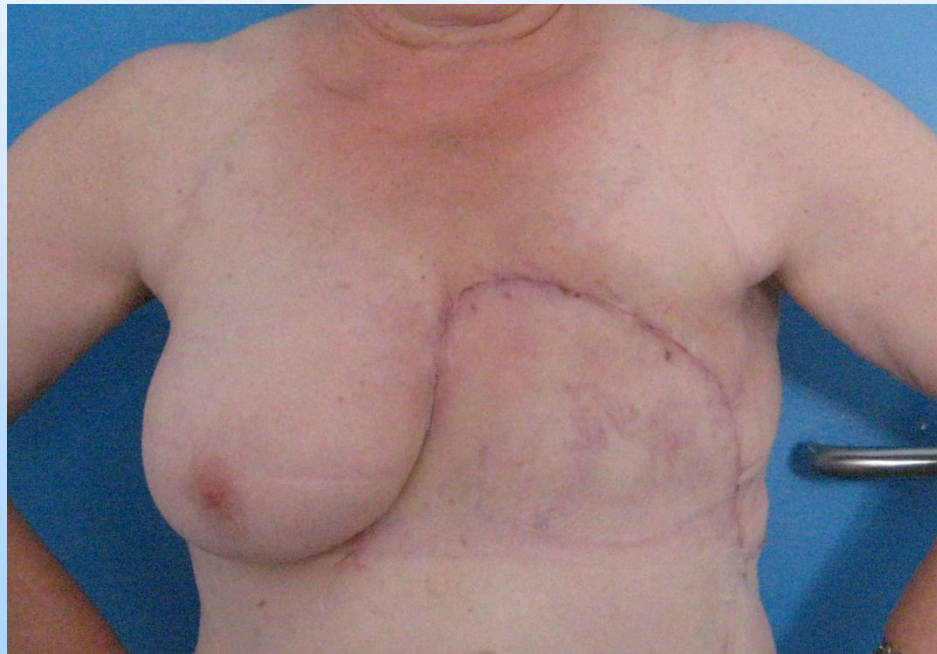

Quality of living



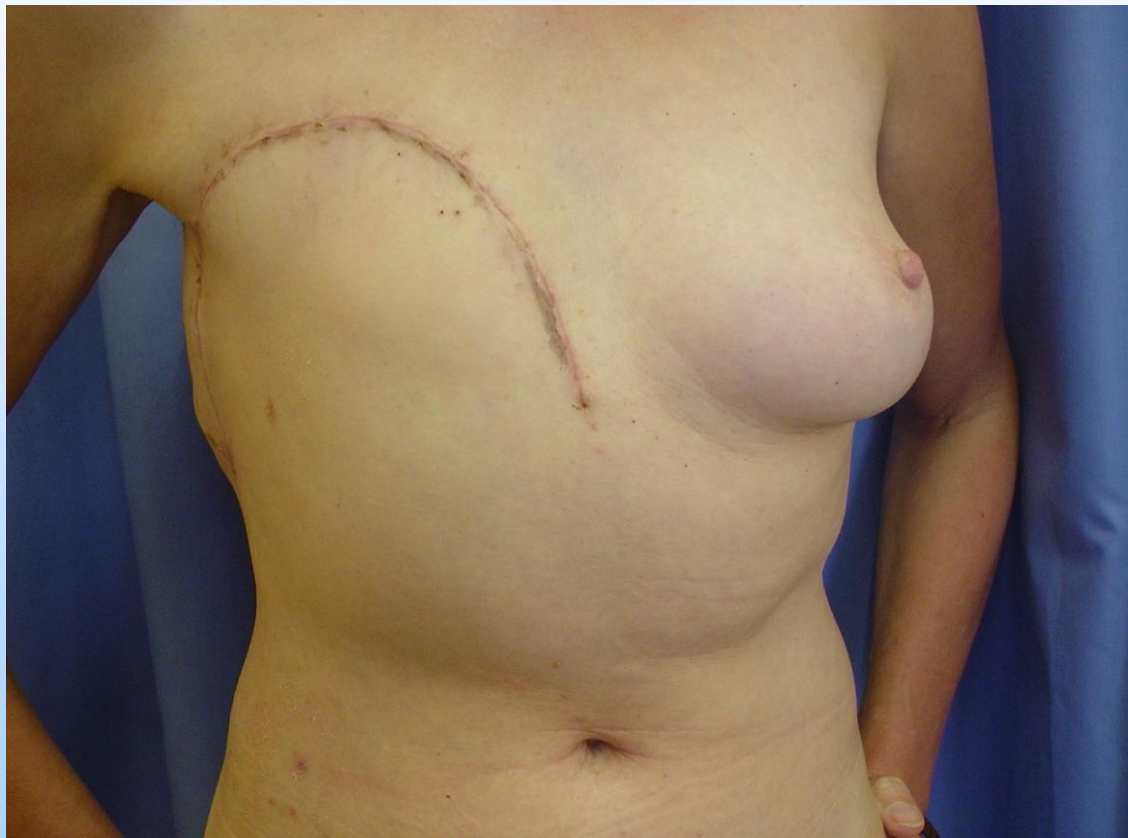

Thank You for Your Attention